Basal Cell Carcinoma, Morpheaform Type

Pearls



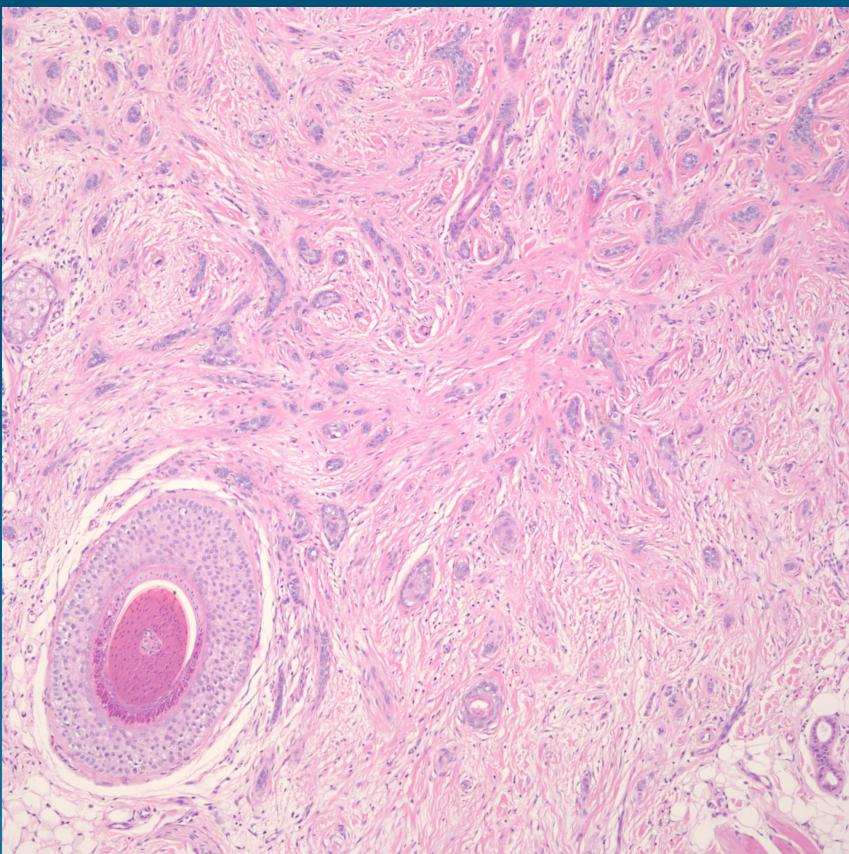

- Infiltrating cords and individual basaloid basophilic cells
- Attachment to overlying epidermis
- Perineural invasion common
- Frequently combined with other aggressive subtypes (sclerosing, infiltrative and micronodular)